



https://doi.org/10.52973/rcfcv-e34289

Revista Científica, FCV-LUZ / Vol. XXXIV, rcfcv-e34289

Effect of *Boswellia serrata* extract on Methotrexate induced testicular damage

Efecto del extracto de Boswellia serrata sobre el daño testicular inducido por Metotrexato

Gözde Arkalı*1[®], Tutku Can Acısu²[®], Nida Badıllı²[®],Edanur Güler–Ekmen¹[®], Osman Sedat Tanyeri¹[®], Abdullah Toz¹[®], Mehmet Çay¹[®], Abdurrauf Yüce¹[®], Mesut Aksakal¹[®]

¹Fırat University, Faculty of Veterinary Medicine, Department of Physiology. Elazığ, Türkiye. ²Fırat University, Faculty of Veterinary Medicine, Department of Reproduction and Artificial Insemination. Elazığ, Türkiye. *Corresponding Author: <u>garkali@firat.edu.tr</u>

ABSTRACT

This study aimed to determine the effect of Boswellia serrata extract on Methotrexate-induced testicular damage by evaluating antioxidant system, reproductive organ weights, some spermatological parametres and serum Testesterone levels. For this purpose, 40 Sprague Dawley rats were divided into 4 groups. 1. Control Group (n=10): No treatment was given for 10 days. 2. B. Serrata Group (n=10): *B.* Serrata was given by gavage at a dose of 500 mg kg^{-1} for 10 days. 3. Methotrexate Group (n=10): Methotrexate was given intraperitoneally as a single dose of 20 mg·kg⁻¹. 4. Methotrexate + B. Serrata Group (n=10): After methotrexate was given intraperitoneally as a single dose of 20 mg·kg⁻¹, 500 mg·kg⁻¹ B. Serrata was given by gavage for 10 days. It was determined that B. Serrata significantly increased serum Testosterone levels (P<0.001), testicular GSH levels (P<0.001), motility of sperm (P<0.001), concentration of sperm (P<0.001), absolute ventral prostate (P<0.001) and absolute seminal vesicles (P<0.05) organ weight in Methotrexate + B. Serrata group. The decrease in testicular MDA levels (P>0.05) and the increase in GSH-Px enzyme activity of testes (P>0.05) and final body weight (P>0.05) were not significant in Methotrexate + B. Serrata group compared to the Methotrexate group. In conclusion, the negative effects of Methotrexate on the male reproductive system can be reduced by administering B. Serrata extract.

Key words: Boswellia serrata extract; Methotrexate; testicular injury; sperm; oxidative stress

RESUMEN

El objetivo fue determinar el efecto del extracto de Boswellia Serrata sobre el daño testicular inducido por metotrexato mediante la evaluación del sistema antioxidante, el peso de los órganos reproductores, algunos parámetros espermatológico y los niveles de testesterona sérica en este estudio. Para ello, 40 ratas Sprague Dawley se dividieron en 4 grupos. 1. Grupo Control (n=10): No se aplicó ningún tratamiento durante 10 días. 2. Grupo de B. Serrata (n=10): B. Serrata se administró a una dosis de 500 mg·kg-1 por sonda durante 10 días. 3. Grupo de metotrexato (n=10): el metotrexato se administró por vía intraperitoneal en una dosis única de 20 mg·kg⁻¹. 4. Grupo de metotrexato + B. Serrata (n = 10): el metotrexato se administró por vía intraperitoneal en una dosis única de 20 mg·kg⁻¹, luego se administró 500 mg·kg⁻¹ de *B. Serrata* por sonda durante 10 días. Se determinó que B. Serrata aumentó significativamente el nivel de testosterona en suero (P<0,001), el nivel de GSH en los testículos (P<0,001), la motilidad de los espermatozoides (P<0,001), la concentración de espermatozoides (P<0,001), el peso absoluto de los órganos de la próstata ventral (P<0,001) de las vesículas seminales (P<0,05) en el grupo de metotrexato + B. Serrata, La disminución en el nivel de MDA de los testículos (P>0,05) y el aumento en la actividad de la enzima GSH-Px de los testículos (P>0,05) y el peso corporal final (P>0,05) no fueron significativos en el grupo de metotrexato + B. Serrata en comparación con el grupo de metotrexato. En conclusión, los efectos negativos del metotrexato en el sistema reproductivo masculino pueden reducirse administrando extracto de B. Serrata.

Palabras clave: Extracto de Boswellia serrata; metotrexato; lesión testicular; semen; estrés oxidativo



INTRODUCTION

Methotrexate (MTX) is a drug, which used to treat various neoplasms such as acute lymphoblastic leukemia, osteosarcoma, non hodgkin lymphoma and certain types of cancer. Methotrexate, which has anti-proliferative, anti-inflammatory and immunomodulatory effects, is used in low doses in inflammatory diseases [1, 2, 3, 4]. Chemotherapeutic drugs affect many systems such as gastrointestinal, liver, kidney, respiratory and skin [5, 6, 7]. Also many chemotherapy agents, including MTX, can cause infertility [8, 9, 10]. In terms of gonadal toxicity of antimetabolites, the most studied drug in laboratory animals is MTX. Low and medium doses of MTX were reported to cause oligospermia but not testicular atrophy in rats (*Rattus norvergicus*)[11]. In some studies, it has been determined that MTX causes degeneration by decreasing germinal epithelial thickness, seminiferous tubule diameter and testicular weight. Additionally MTX has a lethal effect on all spermatogenic cells, especially spermatocytes and spermatids, and reduces the size of sertoli and leydig cells [8, 12]. MTX causes Deoxyribonucleic Acid (DNA) damage and subsequent apoptosis in germ cells. Additionally, MTX application causes a decrease in epididymal sperm count and motility, and an increase abnormal sperm rates [10, 13].

Oxidative stress plays an key role in the pathogenesis of MTX induced testicular damage [14]. Methotrexate causes an increase in free radicals due to impairment of antioxidant defenses and differences in the pro-inflammatory cytokine system in testicular tissue. Oxidative stress caused by the increase in free radicals causes damage to the seminiferous tubules and causes a decrease in germ cells [9, 15]. As a result, testicular dysfunction and fertility problems occur.

Since the toxic effects of medicinal plants are less than chemicals, medicinal plants are widely used to prevent tissue damage. *Boswellia* species (Burseraceae) are one of the most used herbal plants worldwide. *Boswellia serrata* is a plant species belonging to the Burseraceae family. Many pharmacological effects of *B. serrata* such as antioxidant, antiinflamatory, anticancer, antidiabetic have been reported [16]. Most of the effects of *B. serrata* are due to the boswellic acids its contains [17]. Aqueous extracts of *B. serrata*, boswellia oil and methanolic leaf extract's antioxidant activity is dose dependent [16, 17, 18]. *Boswellia* species are used all over the world. However, there is limited literature information on the effect of *B. serrata* on the male reproductive system. This aim of this study was to investigate the effect of *B. serrata*.

MATERIALS AND METHODS

Animals and experimental design

Firat University Local Animal Use Committees (Elazig, Türkiye) approved the experimental protocols of this study with protocol number 2022/18–03. Forty healthy adult male Sprague Dawley rats were procured (10–12 weeks/250–300 g) and maintained from Firat University Experimental Research Centre (Elazig, Türkiye). Polycarbonate cages (Tecniplast Laboratory Animal Equipment, Italy) were used to the animals kepting (a 12 h day night cycle and temperature of $24 \pm 3^{\circ}$ C). Standard commercial pellet food and fresh drinking water were given to animals as *ad libitum*.

The rats were divided into 4 groups, after a one-week adaptation period. 1. Control Group (n=10): No treatment was applied for 10 days.

2. *B. serrata* Group (n=10): *B. serrata* was given at 500 mg·kg⁻¹ dose [<u>19</u>] by gavage for 10 days. 3. Methotrexate Group (n=10): Methotrexate was given by intraperitoneally as a single dose of 20 mg·kg⁻¹[<u>9</u>]. 4. Methotrexate + *B. serrata* Group (n=10): Methotrexate was given by intraperitoneally as a single dose of 20 mg·kg⁻¹[<u>9</u>], then 500 mg·kg⁻¹ *B. serrata* [<u>19</u>] was given by gavage for 10 days.

ELISA analysis

The blood samples were taken into serum tubes and centrifuged (Nüve NF800R, Türkiye)(3220 G/10 min), the serums were separated. Serum Testosterone levels of all animals were measured using rat specific enzyme linked immunosorbent assay (ELISA) kits (sunred 201-11-0260) according to the manufacturer's recommendations. The standard curve was used to determined the concentration of Testosterone hormone.

Analysis of malondialdehyde and antioxidant enzyme activity

Testicular tissue samples were weighed and then homogenized with a mechanical homogenization device (IKA Ultra-Turrax T25) using Tris Buffer (dilution ratio: 1/10, g/v) while maintaining their coldness. The homogenates were centrifuged at 3220 G for 60 min and the supernatant was separated [20]. Malondialdehyde (MDA), Glutathione (GSH) levels, Glutathione peroxidase (GSH-Px) enzyme activities and total protein content were measured from the supernatant. Total protein content was determined according to Lowry method [21] by using spectrophotometre (Shimadzu, UV-1700 PharmaSpec, Kyoto Japan). The method described by Placer *et al.* [22] was used for MDA analysis using spectrophotometer. The method described by Sedlak and Lindsay [23] was used for GSH analysis using spectrophotometer. The method described by Lawrence and Burk [24] was used for GSH-Px enzyme analysis using spectrophotometer.

Analysis of spermatological parameters

Reproductive organs (testes, ventral prostate, seminal vesicles and cauda epididymis) were removed and weighed (HR-250AZ, Türkiye). Epididymal sperm concentration was determined using the hemocytometer method. The right epididymis was minced in 1 mL of 0,09% NaCl and incubated at room temperature for 4 h. After incubation semen was drawn up to the 0.5 line of the pipette (red blood cell count pipette) and 2% eosin solution was drawn up to the 101 line of the pipette. The diluted sperm suspension was transferred to Thoma lame counting chambers (the volume is 0,1 mm³) and counted at 400 (10×40) magnification with using a light microscope (Nikon eclipse Ci-L, Japan). The result was expressed in million/right cauda epididymis. Freshly isolated left cauda epididymal tissue was used for analysis motility of sperm. Percent motility of sperm was assessed using a light microscope (heated stage, 37°C) (Nikon eclipse Ci-L, Japan). For determining abnormal sperm (morphological) percentage, Tris buffer spermatozoa suspension was mixed with eosin nigrosine stain (1.67% eosin, 10% nigrosine and 0.1 M sodium citrate) and peripheral smear slides were prepared, and examined under a light microscope at 400 (10×40) magnification. A total of 200 spermatozoa were examined per slide and the abnormality rates of spermatozoa (total, tail and head) were expressed as a percentage [25, 26].

Statistical analysis

It was determined by Shapiro Wilk normality analysis whether the values obtained as a result of the study showed normal distribution.

As a result of Shapiro Wilk normality analysis, group means normally distributed data were determined by Anova one-way analysis of variance, and differences between groups were determined by Duncan test. Significance level was accepted as P<0.05. SPSS package program (IBM SPSS Version 22.0) was used for statistical evaluations. Data were given as Mean ± Standard Deviation (\bar{x} ±SD).

RESULTS AND DISCUSSIONS

Methotrexate is the most usually used anticancer drug due to its significant benefits. However, it also has side effects on all organs of the body. Due to the high mitotic activity of the testicular germinal epithelium, testicular germinal epithelium is very sensitive to damage caused by cytotoxic drugs [27]. In this study the effects of *B. serrata* on testicular damage caused by MTX were investigated by evaluating body weight, serum Testosterone levels, oxidative stress parameters and spermatological parameters.

In this study, the final body weight and serum Testosterone levels of rats were significantly reduced in the Methotrexate groups (P<0.001) compared to the control group. However, compared to the Methotrexate group while there was no significant difference in final body weight in the Methotrexate + B. serrata group (P>0.05), a significant increase in serum Testosterone level was determined (P<0.001)(FIG 1). Also there was no difference between the control group and the B. serrata group (P>0.05) in final body weight and Testosterone levels (P>0.05). Testicular MDA levels increased (P<0.001) significantly, testicular GSH-Px enzyme activities reduced (P<0.01) significantly and there was no significant difference in GSH levels (*P*>0.05) in Methotrexate group compared to the control group. Compared to the Methotrexate group, while there was no significant difference in GSH-Px enzyme activities and malondialdehyde levels (P>0.05) in the Methotrexate + B. serrata group, a significant increased in GSH level (P<0.001) was determined (TABLE I).

When the effect of *B. serrata* on spermatological parameters and reproductive organs weight were examined, it was observed that sperm motility (P<0.001), sperm concentration (P<0.001), absolute seminal vesicles organ weight (P<0.05) and absolute ventral prostate organ weight (P<0.001) significantly decreased in the Methotrexate

group. When abnormal spermatozoon rates were examined, it was observed that tail and total abnormal spermatozoon rate (P<0.01) significantly increased in *B. serrata* and Methotrexate groups compared to the control group. However compared to the Methotrexate group while there was no significant difference in tail and total abnormal spermatozoon rate (P>0.05) in the Methotrexate + *B. serrata* group, a significant increase in sperm motility (P<0.001), sperm concentration (P<0.001), absolute seminal vesicles organ weight (P<0.05) and TABLES II and III). The study showed that MTX causes testicular damage by increasing oxidative stress and MTX causes deterioration in sperm parametres and Testosteron levels. This is similar to several study on MTX-induced testicular damage [9, 28, 29, 30]

Al-Yahya *et al.* [31] reported that the up to 1000 mg·kg⁻¹ boswellic acid was safe in rats. Singh *et al.* [19] stated that no side effects were observed at the 500 mg·kg⁻¹ dose of *B. serrata*. Sami *et al.* [32] declared that a dose of 500 mg·kg⁻¹ *B. serrata* was more ameliorative than the lowest dose. Therefore, in this study, *B. serrata* dose was chosen as 500 mg·kg⁻¹. Nusier *et al.* reported that doses of *B. serrata* differed in their effects on the rat reproductive system [33].

Some studies [34, 35] have reported that MTX administration causes a decrease in body weight. Padmanabhan *et al.* reported that MTX administration (10 and 20 mg·kg⁻¹, once a week, 10 weeks) resulted in a reduction in final body weight [34]. Armağan *et al.* [35] reported that a 20 mg·kg⁻¹ single dose of MTX administered on the first day caused a decrease in final body weight. This study is parallel to many studies on MTX [8, 33, 34, 35]. However, the increase in final body weight was not statistically significant in the Methotrexate + *B. serrata* group compared to the MTX group (FiG. 1). Singh *et al.* explained that the 500 mg·kg⁻¹ dose group had no effect on the body weights of rats. This study is similar to the study by Singh *et al.* [19].

Oxidative stress is an important factor in male infertility [36]. Therefore, studies suggest that testicular MTX toxicity can be prevented or reduced by the use of antioxidant agents (enzymatic and non-enzymatic) in studies. Different doses of MTX cause oxidative stress, and can have harmful effects on the testicular tissue [8, 34, 37]. In this study, the high MDA levels and low GSH-Px enzyme activities in the MTX group are similar to many studies investigating MTX induced

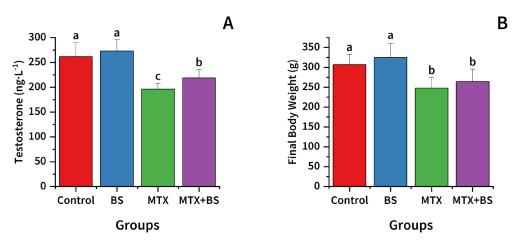

FIGURE 1. (A) Serum Testosterone levels of groups (P<0.001), (B) Body Weight (P<0.001). Values were expressed as mean and standard deviation ($\bar{x}\pm$ SD)

<i>TABLE I</i> Malondialdehyde Levels, Glutathione Levels and Glutathione Peroxidase Enzyme Activity in Testes Tissue (Mean±SD)							
Groups	MDA (nmol·g ^{.1} tissue)	GSH (nmol·g ⁻¹ tissue)	GSH–Px (IU∙gr prot¹)				
Control	72.64 ± 10.02^{b}	1.84 ± 0.29^{b}	$122.58 \pm 15.47^{\circ}$				
BS	77.12±18.70 ^b	1.91±0.35 ^b	133.73±11.05°				
MTX	137.27±41.11ª	1.86±0.11 ^b	$97.25 \pm 17.40^{\text{b}}$				
MTX+BS	118.71±38.78ª	2.55±0.18ª	100.10±29.12 ^b				
Significant	<i>P</i> <0.001	<i>P</i> <0.001	<i>P</i> <0.01				

oxidative stress in testicular tissue [9, 37, 38, 39]. MTX causes cells to become sensitive to ROS and reduces the antioxidant enzyme system effectiveness in the cells. In this study, the decrease in MDA levels and increase GSH-Px enzyme activity level in the Methotrexate + B. serrata group wasn't significant compared to the Methotrexate group (TABLE I). But increased GSH levels in testicular tissue were statistically significant in Methotrexate + B. serrata group (TABLE I). Doaee et al. suggest that B. serrata resin extract plays a role as an antiinflammatory and antioxidant agent, protecting nigrostriatal dopaminergic neurons and ameliorating motor disorders in rat with Parkinson's disease [40]. Tohamy et al. reported that B. serrata showed a protective effect against testicular damage caused by Fipronil poisoning on the male rat model for 60 days [41]. In this study, significant difference in antioxidant properties of B. serrata was determined only in GSH levels (P<0.001) (TABLE I). Gupta et al. in a study, which they examined the relationship between the antioxidant, antiproliferative and antimicrobial activities of topographically collected B. serrata oleo gum resin and the boswellic acid concentration, showed that the extracts antioxidant activities could be because of the percentage of boswellic acids (BAs) [42].

MTX induced oxidative stress caused testicular damage and reduced Testosterone levels by directly effect spermatogenic, sertoli and leydig cells and therefore reduced Testosterone levels [43]. The sperm is highly susceptible to damage caused by oxidative stress. This leads to loss of sperm motility and reduced sperm count. In this study, the concentration of sperm, motility of sperm (TABLE II) and Testosterone concentration of serum (FIG. 1A) was decreased in the Methotrexate group. The concomitant administration of *B. serrata* with MTX significantly increased motility of sperm, concentration of sperm and Testosterone levels of serum as shown in FIG. 1A and TABLE II.

These results are parallel to the study of Tohamy *et al.* [41], in which they reported the protective effect of BA on motility of sperm,

concentration of sperm and Testosterone level of serum. In this study the tail and total abnormal spermatozoon rate (P<0.01) increased in B. serrata, Methotrexate and Methotrexate + B. serrata groups (TABLE II) compared to the control group. The decrease in the abnormal spermatozoa rate was not statistically significant in the Methotrexate + B. serrata group (P>0.05)(TABLE II). However, while B. serrata reduced this adverse effect, the B. serrata group had the highest in the rate of anormal spermatozoon compared to the control group (P<0.01)(TABLE II). In the study by Tohamy et al. [41] in which they invigestigated the effect of boswellic acid on Fipronil induced male reproductive toxicity, it was observed that the rate of coiled tail and bent head sperm in the boswellic acid group at a dose of 500 mg·kg⁻¹ was higher than the control group.

Additionally, MTX caused a decrease in ventral prostate weight (P<0.001) and seminal vesicles weights (P<0.05). However, in this study, the decrease in testes, epididymis, cauda epididymis organ weights as a result of MTX application was not found to be significant (P>0.05) (TABLE III). There are different results regarding male reproductive organ weights in studies conducted with a dose of 20 mg·kg⁻¹ Methotrexate. Yüncü et al. reported that intraperitoneal MTX caused a decrease in testicular weight [43]. Aslankoc et al. reported that intraperitoneal MTX did not affect testes weight, but MTX caused a decrease in epididiymis organ weights [44]. Güvenç et al. reported that intraperitoneal MTX did not affect weights of testes, epididiymis, and cauda epididymis organs, but MTX administration led to a decrease in absolute ventral prostate weight and seminal vesicles weight [9]. This study is similar to the study of Güvenç et al. [9]. In this study; B. serrata showed a positive effect on the MTX induced reduction in seminal vesicles (P<0.05) and ventral prostate weight (P<0.001), (TABLE III). This study is similar to the study of Tohamy et al. [41].

TABLE III	
Effects of Boswellia serrata on Abs	solute Reproductive
Organ Weights (g) (Me	ean ± SD)

Absolute Reproductive Organ Weights (g)								
Groups	Testes (Right+Left)/2	Epididymis (Right+Left)/2	Cauda Epididymis	Seminal Vesicles	Ventral Prostate			
Control	1,36±0,15	0,49±0,02	0,20±0,03	1,28±0,16ª	$0,42\pm0,07^{a}$			
BS	1,43±0,09	0,48±0,03	0,20±0,01	1,30±0,36ª	$0,45 \pm 0,09^{a}$			
MTX	1,35±0,12	0,46±0,05	0,18±0,02	$0,96 \pm 0,30^{ m b}$	0,17±0,03 ^c			
MTX+BS	1,41±0,15	0,49±0,07	0,20±0,03	$1,24 \pm 0,20^{a}$	$0,24 \pm 0,07^{b}$			
Significant	<i>P</i> >0.05	<i>P</i> >0.05	<i>P</i> >0.05	<i>P</i> <0.05	<i>P</i> <0.001			

TABLE II Effects of Boswellia serrata on Spermatological Parametres (Mean±SD) Spermatological Parameters								
Head	Tail	Total						
Control	75.18±12.38ª	127.90±50.97ª	3.01±1.37	2.44 ± 0.68^{b}	5.40±1.57 ^b			
BS	68.66±13.98ª	127.90±30.22ª	3.57±0.64	4.90 ± 1.66^{a}	8.14±0.87ª			
MTX	29.16±16.97⁵	47.75±21.09°	4.11±1.96	5.00 ± 1.5^{a}	8.37±2.73ª			
MTX+BS	68.14±23.83ª	90.25±29.14 ^b	3.00±0.94	4.11±1.59ª	6.80 ± 1.81^{ab}			
Significant	<i>P</i> <0.001	<i>P</i> <0.001	<i>P</i> >0.05	<i>P</i> <0.01	<i>P</i> <0.01			

CONCLUSION

In conclusion, significant improvement was determined in motility of sperm, count of sperm, Testosterone level of serum and GSH level of testes. However no significant difference was detected in abnormal spermatozoon rate, MDA level and GSH-Px enzyme activity after *B. serrata*. Different doses of *B. serrata* should be investigated through different mechanisms in MTX induced testicular damage. At the same time, it was thought that *B. serrata* application should be studied at different times.

Limitations of the study

We were not able evaluate the amount of boswellic acids in *B.* serrata extract and histology of the testis due to the budget constraint and lack of equipment.

Conflict of interest

The authors declare no conflicts of interest.

ACKNOWLEDGEMENTS

This present study was funded by the Scientific Research Projects Coordination Unit of Firat University (Project No: VF.23.12).

BIBLIOGRAPHICS REFERENCES

- Schilsky RL. Methotrexate: An effective agent for treating cancer and building careers. The polyglutamate era. Stem Cells.
 [Internet]. 1996; 1(4):244–247. doi: <u>https://doi.org/k4pd</u>
- [2] Ede AEV, Laan RF, Blom HJ, De Abreu RA, Van De Putte. Methotrexate in rheumatoid arthritis: an update with focus on mechanisms involved in toxicity. Seminars in Arthritis Rheumatism. [Internet]. 1998; 27(5):277–292. doi: <u>https://doi.org/b644pk</u>
- [3] Kishi T, Tanaka Y, Ueda K. Evidence for hypomethylation in two children with acute lymphoblastic leukemia and leukoencephalopathy. Cancer. [Internet]. 2000; 89(4):925–931. doi: <u>https://doi.org/d39chz</u>
- [4] Gaies E, Jebabli N, Trabelsi S, Salouage I, Charfi R, Lakhal M, Klouz A. Methotrexate side effects: review article. J. Drug Metabol. Toxicol. [Internet]. 2012; 3(4):1–5.doi: <u>https://doi.org/k4pf</u>
- [5] Braun J. Optimal administration and dosage of methotrexate. Clinic. Experim. Rheumatol. 2010; 28(5):46–51.
- [6] Jahovic, N, Sener G, Cevik H, Ersoy Y, Arbak S, Yeğen BC. Amelioration of methotrexate-induced enteritis by melatonin in rats. Cell Biochem. Funct. [Internet]. 2004; 22(3):169–78. doi: https://doi.org/fc489q
- [7] Sener G, Eksioglu-Demiralp E, Cetiner M, Ercan F, Yeğen BÇ. Beta-glucan ameliorates methotrexate-induced oxidative organ injury via its antioxidant and immunomodulatory effects. Europ.J. Pharmacol. [Internet]. 2006; 542(1-3):170–178. doi: <u>https://doi.org/d2zbgf</u>
- [8] Serati-Nouri H, Azarmi YA, Movahedin M. Effect of growth hormone on testicular dysfunction induced by methotrexate in rats. Androl. [Internet]. 2009; 41:105–110. doi: <u>https://doi.org/b9mg72</u>

- [9] Güvenç M, Aksakal M. Ameliorating effect of kisspeptin-10 on methotrexate-induced sperm damages and testicular oxidative stress in rats. Androl. [Internet]. 2018; 50(8):e13057. doi: <u>https:// doi.org/gfbr6s</u>
- [10] Padmanabhan S, Tripathi DN, Vikram A, Ramarao P, Jena GB. Cytotoxic and genotoxic effects of methotrexate in germ cells of male Swiss mice. Mutation Res./Genet. Toxicol. Environm. Mutagen. [Internet]. 2008; 655(1–2):59–67. doi: https://doi.org/ftt3c2
- [11] Johnson FE, Farr SA, Mawad M, Woo YCS. Testicular cytotoxicity of intravenous methotrexate in rats. J. Surgic. Oncol. [Internet]. 1994; 55:175–178. doi: <u>https://doi.org/bqhvdh</u>
- [12] Saxena AK, Dhungel S, Bhattacharya S, Jha CB, Srivastava AK. Effect of chronic low dose of methotrexate on cellular proliferation during spermatogenesis in rats. Arch. Androl. [Internet]. 2004; 50:33–35. doi: <u>https://doi.org/fbkbqm</u>
- [13] Palo AK, Choudhury RC. Modulation of methotrexateinduced cytogenotoxicity in mouse spermatogonia and its transmission in the male germline by caffeine. Environm. Toxicol. Pharmacol. [Internet]. 2006; 21:254–259. doi: <u>https://doi.org/dv68bj</u>
- [14] Öktem F, Yilmaz HR, Ozguner F, Olgar S, Ayata A, Uzar E, Uz E. Methotrexate-induced renal oxidative stress in rats: the role of a novel antioxidant caffeic acid phenethyl ester. Toxicol. Industr. Health. [Internet]. 2006; 22:241-247. doi: <u>https://doi.org/cvzsdj</u>
- [15] Belhan S, Özkaraca M, Kandemir FM, Gülyüz F, Yıldırım S, Ömür AD, Yener Z. Effectiveness of hesperidin on methotrexate-induced testicular toxicity in rats. Kafkas Üniversitesi Veteriner Fakültesi Dergisi. [Internet]. 2017; 23(5):789–796. doi: https://doi.org/k6kc
- [16] Al-Yasiry ARM, Kiczorowska B. Frankincense-therapeutic properties. Postępy Higieny i Medycyny Doświadczalnej. [Internet]. 2016; 70:380-391. doi: <u>https://doi.org/k4pg</u>
- [17] Hussain H, Al-Harrasi A, Csuk R, Shamraiz U, Green IR, Ahmed I, Khan IA, Ali Z. Therapeutic potential of boswellic acids: a patent review (1990–2015). Expert Opinion on Therap. Patents. [Internet]. 2017; 27(1):81–90. doi: <u>https://doi.org/k4ph</u>
- [18] Sharma A, Upadhyay J, Jain A, Kharya MD, Namdeo A, Mahadik KR. Antioxidant activity of aqueous extract of *Boswellia serrata*. J. Chem. Bio. Phy. Sci. 2011; 1(1):60–71.
- [19] Singh P, Chacko KM, Aggarwal ML, Bhat B, Khandal RK, Sultana S, Kuruvilla BT. A-90 Day Gavage Safety Assessment of *Boswellia* serrata in rats. Toxicol. Intern. [Internet]. 2012; 19(3):273–278. doi: <u>https://doi.org/k4pk</u>
- [20] Arkali G, Aksakal M, Kaya ŞÖ. Protective effects of carvacrol against diabetes-induced reproductive damage in male rats: Modulation of Nrf2/HO-1 signalling pathway and inhibition of Nf-kB-mediated testicular apoptosis and inflammation. Androl. [Internet]. 2021; 53:e13899. doi: <u>https://doi.org/k4pn</u>
- [21] Lowry OH. Protein measurement with folin phenol reagent. J. Biol. Chem. 1951; 193:265–275.
- [22] Placer ZA, Cushman LL, Johnson BC. Estamination of product of lipid peroxidation (Malonlydialdehyde) in biochemical systems. Analyt. Biochem. [Internet]. 1966; 16:359–64. doi: <u>https://doi.org/b96rpj</u>

- [23] Sedlak J, Lindsay RH. Estimation of total protein bound and nonprotein sulfhydryl groups in tissue with Ellmann's reagent. Analyt. Biochem. [Internet]. 1968; 25:192–205. doi: <u>https://doi.org/csbsfm</u>
- [24] Lawrence RA, Burk RF. Glutathione peroxidase activity in selenium-deficient rat liver. Biochem. Biophys. Res. Commun. [Internet]. 1976; 71:952–958. doi: <u>https://doi.org/d3vv59</u>
- [25] Türk G, Ateşşahin A, Sönmez M, Yüce A, Çeribaşı AO. Lycopene protects against cyclosporine A-induced testicular toxicity in rats. Theriogenol.[Internet]. 2007; 67:778–785. doi: <u>https://doi.org/fxghnh</u>
- [26] Sönmez M, Türk G, Yüce A. The effect of ascorbic acid supplementation on sperm quality, lipid peroxidation and testosterone levels of male Wistar rats. Theriogenol. [Internet]. 2005; 63(7):2063-2072. doi: <u>https://doi.org/cn6kn5</u>
- [27] Armagan A, Uzar E, Uz E, Yilmaz HR, Kutluhan S, Koyuncuoglu HR, Soyupek S, Cam H, Serel TA. Caffeic acid phenethyl ester modulates methotrexate-induced oxidative stress in testes of rat. Human Experim. Toxicol. [Internet]. 2008; 27(7):547-552. doi: <u>https://doi.org/c4drd3</u>
- [28] Aldhahrani A, Soliman MM, Althobaiti F, Alkhedaide A, Nassan MA, Mohamed WA, Youssef GBA, Said AM. The modulatory impacts of *Glycyrrhiza glabra* extract against methotrexateinduced testicular dysfunction and oxidative stress. Toxicol. Res. [Internet]. 2021; 10 (4): 677–686. doi: <u>https://doi.org/k4pr</u>
- [29] Belhan S, Çomaklı S, Küçükler S, Gülyüz F, Yıldırım S, Yener Z. Effect of chrysin on methotrexate-induced testicular damage in rats. Androl. [Internet]. 2019; 51:e13145. doi: <u>https://doi.org/gmcjq8</u>
- [30] Mansour DF, Saleh DO, Ahmed-Farid OA, Rady M, Bakeer RM, Hashad IM. Ginkgo biloba extract (EGb 761) mitigates methotrexate-induced testicular insult in rats: Targeting oxidative stress, energy deficit and spermatogenesis. Biomed Pharmacother. [Internet]. 2021; 143:112201. doi: <u>https://doi.org/k4ps</u>
- [31] Al-Yahy AA, Asad M, Sadaby A, Alhussaini MS. Repeat oral dose safety study of standardized methanolic extract of *Boswellia* sacra oleo gum resin in rats. Saudi J. Biol. Sci. [Internet]. 2020; 27:117-123. doi: <u>https://doi.org/k4pt</u>
- [32] Sami MM, Ali EA, Galhom RA, Youssef AM, Mohammad HM. Boswellic acids ameliorate doxorubicin-induced nephrotoxicity in mice: A focus on antioxidant and antiapoptotic effects. Egyptian J. Basic Appl. Sci. [Internet]. 2019; 6:10–24. doi: https://doi.org/dhvvg8
- [33] Nusier MK, Bataineh HN, Bataineh ZM, Daradka HM. Effect of frankincense (*Boswellia thurifera*) on reproductive system in adult male rat. J. Health Sci. [Internet]. 2007; 53:365–370. doi: <u>https://doi.org/k4pv</u>
- [34] Padmanabhan S, Tripathi DN, Vikram A, Ramarao P, Jena GB. Methotrexateinduced cytotoxicity and genotoxicity in germ cells of mice: Intervention of folic and folinic acid. Mutation Res./Genet. Toxicol. Environm. Mutagenesis. [Internet]. 2009; 673:43–52. doi: <u>https://doi.org/c23bc7</u>
- [35] Armagan A, Uzar E, Uz E, Yilmaz HR, Kutluhan S, Koyuncuoglu HR, Soyupek S, Cam H, Serel TA. Caffeic acid phenethyl ester modulates methotrexate-induced oxidative stress in testes of rat. Human Experim. Toxicol. [Internet]. 2008; 27(7):547-552. doi: <u>https://doi.org/c4drd3</u>

- [36] Vardi N, Parlakpinar H, Ates B, Cetin A, Otlu A. Antiapoptotic and antioxidant effects of beta-carotene against methotrexateinduced testicular injury. Fertil. Steril. [Internet]. 2009; 92(6):2028-2033. doi: <u>https://doi.org/b2n98v</u>
- [37] Eid NAS, Shibata MA, Ito Y, Kusakabe K, Hammad H, Otsuki Y. Involvement of Fas system and active caspases in apoptotic signalling in testicular germ cells of ethanol-treated rats. Intern. J. Androl. [Internet]. 2002; 25(3):159–167. doi: <u>https://doi.org/fq69t5</u>
- [38] Sherif IO, Al-Mutabagan LA, Sarhan OM. Ginkgo biloba extract attenuates methotrexate-induced testicular injury in rats: Crosstalk between oxidative stress, inflammation, apoptosis, and miRNA-29a expression. Integrative Cancer Therap. [Internet]. 2020; 19:e-1534735420969814. doi: https://doi.org/k4pz
- [39] Yuluğ E, Türedi S, Alver A, Türedi S, Kahraman C. Effects of resveratrol on methotrexate-induced testicular damage in rats. The Scientif. World J. [Internet]. 2013; 2013:489659. doi: <u>https:// doi.org/gb7xk7</u>
- [40] Doaee P, Rajaei Z, Roghani M, Alaei H, Kamalinejad M. Effects of *Boswellia serrata* resin extract on motor dysfunction and brain oxidative stress in an experimental model of Parkinson's disease. Avicenna J. PhytoMed. 2019; 9(3):281–290.
- [41] Tohamy HG, El-kazaz SE, Alotaibi SS, İbrahiem HS, Shukry M, Mahmoud Dawood AO. Ameliorative effects of boswellic acid on fipronil-induced toxicity: Antioxidant state, apoptotic markers, and testicular steroidogenic expression in male rats. Anim. [Internet]. 2021; 11(5):1302. doi: <u>https://doi.org/k4p5</u>
- [42] Gupta M, Singh S, Kurmi A, Luqman S, Saikia D, Thomas M, Rout PK. Correlation of boswellic acids with antiproliferative, antioxidant and antimicrobial activities of topographically collected *Boswellia serrata* oleo-gum-resin. PhytoMed. [Internet]. 2022; 2:100289. doi: <u>https://doi.org/k4p7</u>
- [43] Yüncü M, Bükücü N, Bayat N, Sencar L, Tarakçıoğlu M. The effect of vitamin E and L-carnitine against methotrexate-induced injury in rat testis. Turkish J. Med. Sci. [Internet]. 2015; 45:517– 525. doi: <u>https://doi.org/k4p8</u>
- [44] Aslankoc R, Ozmen O, Ellidag HY. Ameliorating effects of agomelatine on testicular andepididymal damage induced by methotrexate in rats J Biochem. Molec. Toxicol. [Internet]. 2020; 34:e22445. doi: <u>https://doi.org/k4qb</u>